- EYES
- NOSTRIL
- MOUTH
- OPERCULUM
- SCALES
- LATERAL LINE
- FINS
- DORSAL
- PELVIC
- ANAL
- VENTRAL
- LIVER
- STOMACH
- GILLS
- INTESTINE
- PYLORIC
- CÆCUM
- SWIM BLADDER
- OVARIES/TESTES
- VENTRICLE
- KIDNEY

External view of the white croaker.



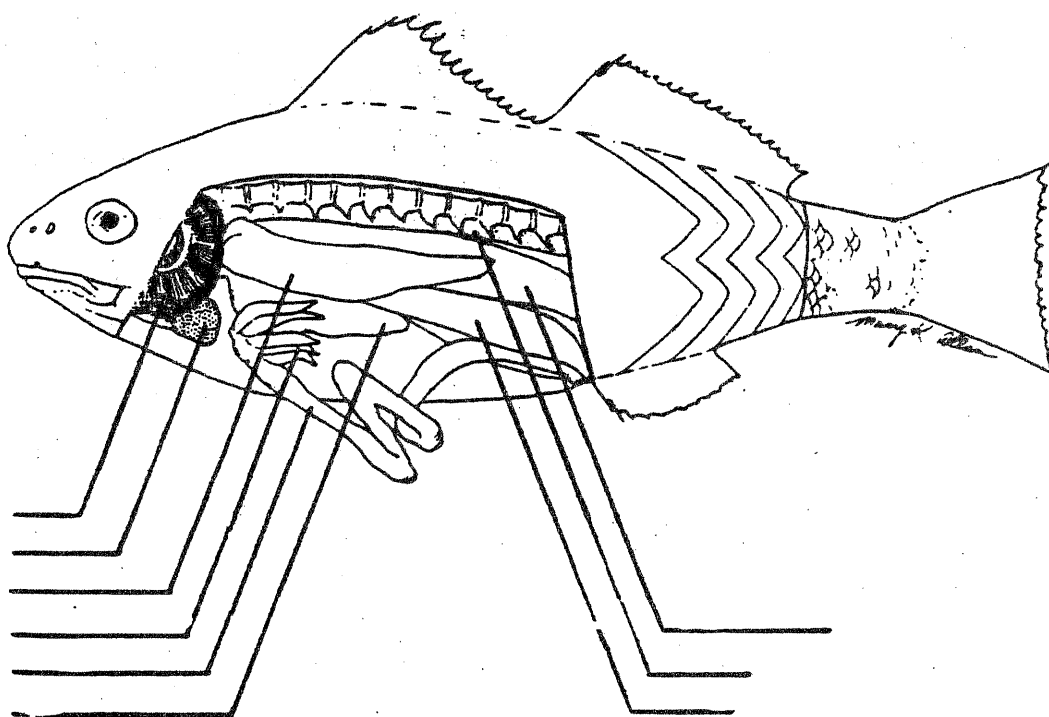

Internal anatomy of the white croaker.